ORIGINAL ARTICLE

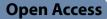



Consensus for management of sacral fractures: from the diagnosis to the treatment, with a focus on the role of decompression in sacral fractures

Alessandro Aprato^{1*}, Luigi Branca Vergano², Alessandro Casiraghi³, Francesco Liuzza⁴, Umberto Mezzadri⁵, Alberto Balagna¹, Lorenzo Prandoni⁶, Mohamed Rohayem⁷, Lorenzo Sacchi³, Amarildo Smakaj⁴, Mario Arduini⁸, Alessandro Are⁹, Concetto Battiato¹⁰, Marco Berlusconi¹¹, Federico Bove⁵, Stefano Cattaneo¹², Matteo Cavanna¹¹, Federico Chiodini¹³, Matteo Commessatti¹⁴, Francesco Addevico⁵, Rocco Erasmo¹⁵, Alberto Ferreli¹⁶, Claudio Galante¹², Pietro Domenico Giorgi⁵, Federico Lamponi¹⁷, Alessandro Moghnie¹⁸, Michel Oransky¹⁹, Antonio Panella²⁰, Raffaele Pascarella²¹, Federico Santolini²², Giuseppe Rosario Schiro⁵, Marco Stella²², Kristijan Zoccola²³ and Alessandro Massé¹

Abstract

Background There is no evidence in the current literature about the best treatment option in sacral fracture with or without neurological impairment.

Materials and methods The Italian Pelvic Trauma Association (A.I.P.) decided to organize a consensus to define the best treatment for traumatic and insufficiency fractures according to neurological impairment.

Results Consensus has been reached for the following statements: When complete neurological examination cannot be performed, pelvic X-rays, CT scan, hip and pelvis MRI, lumbosacral MRI, and lower extremities evoked potentials are useful. Lower extremities EMG should not be used in an acute setting; a patient with cauda equina syndrome associated with a sacral fracture represents an absolute indication for sacral reduction and the correct timing for reduction is "as early as possible". An isolated and incomplete radicular neurological deficit of the lower limbs does not represent an indication for laminectomy after reduction in the case of a displaced sacral fracture in a high-energy trauma, while a worsening and progressive radicular neurological deficit represents an indication. In the case of a displaced sacral fracture and neurological deficit with imaging showing no evidence of nerve root compression, a laminectomy after reduction is a neurological deficit in the presence of a displaced sacral fracture with nerve compression on MRI, a laminectomy after reduction may be indicated. In the case of an indication to perform a sacral decompression, a first attempt with closed reduction through external manoeuvres is not mandatory. Transcondylar traction does not represent a valid method for performing a closed decompression. Following a sacral decompression, a sacral fixation (e.g. sacroiliac screw, triangular osteosynthesis, lumbopelvic fixation) should be performed. An isolated and complete radicular neurological deficit of the lower limbs represents an indication

*Correspondence:

Alessandro Aprato ale aprato@hotmail.com

Full list of author information is available at the end of the article



© The Author(s) 2023, corrected publication 2023. **Open Access** This article is licensed under a Creative Commons Attribution 4.0 International License, which permits use, sharing, adaptation, distribution and reproduction in any medium or format, as long as you give appropriate credit to the original author(s) and the source, provide a link to the Creative Commons licence, and indicate if changes were made. The images or other third party material in this article are included in the article's Creative Commons licence, unless indicated otherwise in a credit line to the material. If material is not included in the article's Creative Commons licence and your intended use is not permitted by statutory regulation or exceeds the permitted use, you will need to obtain permission directly from the copyright holder. To view a copy of this licence, visit http://creativecommons.org/licenses/by/4.0/. for laminectomy after reduction in the case of a displaced sacral fracture in a low-energy trauma associated with imaging suggestive of root compression. An isolated and incomplete radicular neurological deficit of the lower limbs does not represent an absolute indication. A worsening and progressive radicular neurological deficit of the lower limbs represents an indication for laminectomy after reduction in the case of a displaced sacral fracture in a low-energy trauma associated with imaging suggestive of root compression. In the case of a displaced sacral fracture in a low-energy trauma associated with imaging suggestive of root compression. In the case of a displaced sacral fracture and neurological deficit in a low-energy trauma, sacral decompression followed by surgical fixation is indicated.

Conclusions This consensus collects expert opinion about this topic and may guide the surgeon in choosing the best treatment for these patients.

Level of Evidence: IV.

Trial registration: not applicable (consensus paper).

Keywords Sacral fracture, Decompression, Laminectomy, Cauda equina syndrome, Pelvic injuries

Background

Sacral fractures are frequently associated with concomitant neurological injury and range from incomplete radiculopathies to a complete cauda equina syndrome depending on the mechanism of trauma, fracture type and location [1, 16, 20, 21, 43, 49, 53, 54], considering that they can reach up to 62% neurological impairment in sacral transverse fractures [24]. Sacral fractures are estimated to occur in 45% of all pelvic fractures; 4.5% are transverse. Less than 5% of sacral fractures occur as isolated injuries, often resulting from a direct blow or fall onto the sacrum. Because of the location of the lumbosacral plexus with respect to the sacrum, 25% of sacral fractures are associated with a neurologic injury. The widely accepted classification system of vertical sacral fractures was proposed by Denis and based on the location of the fracture (lateral to, through or medial to neural foramina; zones I-III) and their association with neurologic injury [2, 20]. Medialization of the fracture line and presence of additional transverse sacral fractures increase the prevalence of concomitant neurologic injury [3, 25, 62, 65]. Subsequent sacral classifications are mainly concerned with fracture morphology and do not consider neurologic injury as a determinant affecting surgical management [4, 30, 31]. Recently, efforts have begun to develop a comprehensive sacral fracture classification system that integrates neurologic status as a major determinant of the indication for surgical intervention [5, 17, 22, 26, 42, 47, 64]. Present guidelines for traumatic neurologic injury in patients with ongoing neural element compression have been shaped basically by the Surgical Timing in Acute Spinal Cord Injury Study (STASCIS) trial [6]. Therefore, there is great interest in having an orthopaedic point of view on this topic. The sacrum has a unique biomechanical feature because of the lack of segmental motion. Moreover, many sacral fractures are treated by trauma surgeons without formal spine surgery training [8]. At the moment there is no consensus on neurological monitoring, timing or type of surgical intervention (direct or indirect compression, with or without fixation) in complete and incomplete sacral neurological injuries [14, 15, 58–61].

A consideration that is worth subscribing to is that sacral fractures can occur in high-energy trauma in association with some other lesions of the pelvis, rachis or other districts; but, still, they can also occur in lowenergy trauma in old patients, the so-called insufficiency fractures. Sacral insufficiency fractures can also result in neurological impairment, but little is known from the present literature about this kind of setting. Some authors suggest a possible role of sacral decompression in progressive neurological deficit associated with sacral insufficiency fractures, but with a lack of data supporting this strategy, the debate continues [8, 55, 56].

Methods

Regulations used in order to conduct the Consensus Conference (CC) were adopted from "*The Methodological Manual* — *How to Organise a Consensus Conference*". Levels of evidence (LoE) come from the Oxford Centre for Evidence-based Medicine.

The organizing committee undertook the critical revision of the literature: five authors independently performed a Higher Health Institute systematic literature review according to PRISMA statements. Medical Subject Headings (MeSH) terms were used with the search strings: "Sacral" and "fractures" and "decompression" or "neurological deficit" or "timing"; "sacral fractures" and "neurological decompression"; "sacral fractures" "surgery"; "insufficiency sacral fractures" and "treatment".

These terms were sequentially searched using the following databases: MEDLINE, PubMed, EMBASE, Scopus, and Cochrane Database of Systematic Reviews. Databases are the main tools for researching the literature. The following inclusion criteria were used: all articles focusing on the management of sacral fractures associated with or not associated with a neurological deficit were considered from case report to meta-analysis, considering the level of statistical relevance and populations of the various studies.

Inclusion criteria consisted of published studies pertinent to our research question between the years 1977 and 2023. Results were limited to humans and to papers published in the English language, although some studies in French were also included.

Conferences, abstracts, theses, unpublished reports and commercial advertisements were excluded as the level of evidence was considered too low.

Initially, titles of articles which met the inclusion criteria were screened for primary inclusion. All the obtained abstracts were further evaluated for acceptability. The full texts of articles which met the relevance and inclusion criteria were obtained and reviewed, paying particular attention to relevance to our research questions. A manual cross reference search of relevant studies was performed, and the related relevant papers were also retrieved. The acquisition of articles is summarised in the flow-chart diagram (Fig. 1).

After the literature searches, the authors provided a comprehensive summary document divided into 20 unsolved questions summarized in 6 sections: diagnostic process, sacral fracture and cauda equina syndrome, sacral fracture and peripheral nerve deficit, late decompression, surgical technique and insufficiency fractures. Those 20 questions were discussed with the society board panel and the following 20 recommendations were proposed.

Proposed recommendations

Section 1: Diagnostic process

- 1. If a complete neurological examination (e.g. intubated polytraumatized patient) cannot be performed, pelvic X-rays are useful.
- 2. If a complete neurological examination (e.g. intubated polytraumatized patient) cannot be performed, a CT scan is useful.
- 3. If a complete neurological examination (e.g. intubated polytraumatized patient) cannot be performed, hip and pelvis MRI is useful.
- 4. If a complete neurological examination (e.g. intubated polytraumatized patient) cannot be performed, lumbosacral MRI is useful.
- 5. If a complete neurological examination (e.g. intubated polytraumatized patient) cannot be performed, lumbosacral evoked lower extremities potentials are useful.
- 6. Lower extremities EMG should not be used in an acute setting.

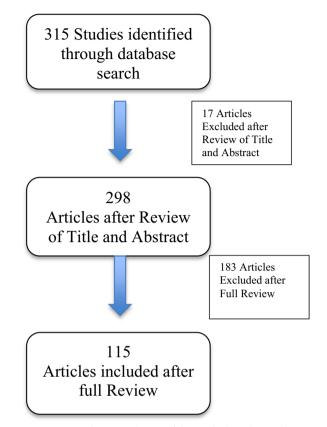

Fig. 1 Diagram showing selection of the articles based on inclusion and exclusion criteria

Section 2: Sacral fracture and cauda equina syndrome

- 7. A patient with cauda equina syndrome (lower extremities neurological deficit, erectile dysfunction, urinary retention/urinary or faecal incontinence and saddle anaesthesia) associated with a sacral fracture represents an absolute indication for sacral reduction and fixation.
- 8. In a patient with cauda equina syndrome (lower extremities neurological deficit, erectile dysfunction, urinary retention/urinary or faecal incontinence and saddle anaesthesia) associated with a sacral fracture, the correct timing for reduction and fixation is "as early as possible".

Section 3: Sacral fracture and peripheral nerve deficit

9. An isolated and complete radicular neurological deficit of the lower limbs represents an indication for laminectomy after reduction in the case of a displaced sacral fracture in a high-energy trauma associated with imaging suggestive of root compression.

- 10. An isolated and incomplete radicular neurological deficit of the lower limbs does not represent an indication to laminectomy after reduction in the case of a displaced sacral fracture in a high-energy trauma associated with imaging suggestive of root compression.
- 11. Worsening and progressive radicular neurological deficit of the lower limbs represents an indication for laminectomy after reduction in the case of a displaced sacral fracture in a high-energy trauma associated with imaging suggestive of root compression.
- 12. In the case of a displaced sacral fracture and neurological deficit with imaging showing no evidence of nerve root compression, a laminectomy after reduction is not indicated.

Section 4: Late decompression

13. In a patient who was not initially investigated from a neurological point of view (neither physical examination nor imaging), due to general circumstances, but then clinical investigation after 72 h identifies a neurological deficit in the presence of a displaced sacral fracture with nerve compression on MRI, a laminectomy after reduction is indicated.

Section 5: Surgical technique

- 14. If there is an indication to perform a sacral decompression, a first attempt with closed reduction through external manoeuvres is not mandatory.
- 15. Transcondylar traction does not represent a valid method of closed decompression in unstable unilateral pelvic fractures and vertical-shear type fractures.
- 16. Following a sacral decompression, a sacral fixation (e.g. sacroiliac screw, triangular osteosynthesis, lumbopelvic fixation) should be performed.

Section 6: Insufficiency fractures

- 17. An isolated and complete radicular neurological deficit of the lower limbs represents an absolute indication for laminectomy after reduction in the case of a displaced sacral fracture in a low-energy trauma associated with imaging suggestive of root compression.
- 18. An isolated and incomplete radicular neurological deficit of the lower limbs does not represent an absolute indication for laminectomy after reduction in the case of a displaced sacral fracture in a

low-energy trauma associated with imaging suggestive of root compression.

- 19. Worsening and progressive radicular neurological deficit of the lower limbs represents an indication for laminectomy after reduction in the case of a displaced sacral fracture in a low-energy trauma associated with imaging suggestive of root compression.
- 20. In the case of a displaced sacral fracture and neurological deficit in a low-energy trauma, surgical fixation after performing a sacral decompression is indicated.

All the active members of the society were interviewed as to their agreement or disagreement with the proposed statements. Consensus was reached for each statement if the level of agreement among the members was over 75%. Subsequently, the results were discussed during the annual meeting of the Italian Pelvic Trauma Association.

Results

Agreement rates for each statement are shown in Fig. 2 and the statements approved by consensus are summarized in Table 1. The panel did not reach consensus about the following statements:

- a) An isolated and complete radicular neurological deficit of the lower limbs represents an indication for laminectomy after reduction in the case of a displaced sacral fracture in a high-energy trauma associated with imaging suggestive of root compression.
- b) In a patient who was not initially investigated from a neurological point of view (neither physical examination nor imaging), due to general circumstances, but then clinical investigation after 72 h identifies a neurological deficit in the presence of a displaced sacral fracture with nerve compression on MRI, a laminectomy after reduction is indicated.
- c) An isolated and complete radicular neurological deficit of the lower limbs represents an absolute indication for laminectomy after reduction in the case of a displaced sacral fracture in a low-energy trauma associated with imaging suggestive of root compression.

In the following paragraph, comments by the panel during the final discussion are reported.

The panel emphasized that lumbopelvic CT scan with multiplanar reconstruction is considered strictly necessary for a correct diagnosis and surgical planning. Furthermore, the panel also agreed that hip, pelvis and lumbosacral MRI (Magnetic Resonance Imaging) is useful for detecting radicle kinking and compression of the

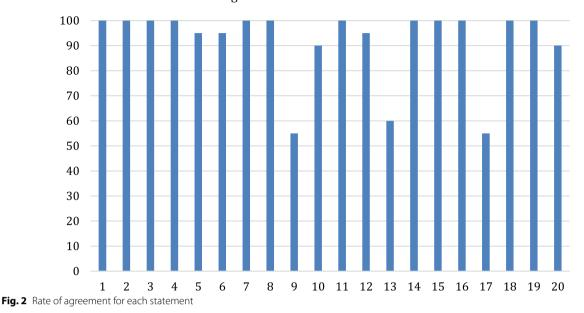

Rate of agreement for each statement

nerve/plexus by the displaced fracture, and it should be performed as early as possible considering the general condition of the patient. Eventually, the panel agreed that timing for all examinations should be chosen according to the patient's general condition.

Regarding statement 6, the panel suggested that EMG may have a clinical application only after at least 3–4 weeks in patients with early deficit, to monitor eventual neurological recovery.

Even if there is no actual evidence that a sacral decompression performed less than 72 h from trauma achieves a better outcome [2], the panel suggested that reduction should be conducted as early as possible, considering the general condition of the patient and type of fracture [46, 47].

Experts agreed in considering an open surgical decompression (reduction and subsequent possible laminectomy \pm fixation) useful where, on the basis of the pre-operative images, a closed decompression would not be conceivable.

In the case of a sacral decompression, a closed reduction for external manoeuvres should be considered only in selected cases; furthermore, external manoeuvres may be indicated only if the patient's general conditions are good enough to allow this treatment in the first 48 h [14, 15].

A consensus was reached regarding the necessity of performing a stabilization after a sacral decompression, but not regarding which type of stabilization technique was the best; the debate is still going on, mainly in comparing sacral screw vs triangular fixation. The panel did not reach consensus regarding the scenario of an isolated and complete radicular neurological deficit of the lower limbs.

Conclusions

According to the consensus, the best way to approach a patient with a suspected neurological impairment associated with a displaced sacral fracture should be based on at least an AP X-ray of the pelvis, eventually followed by CT, useful especially for surgery planning. Pelvic and lumbosacral MRI (Magnetic Resonance Imaging) as well as evoked lower extremities can be useful tools for completing the diagnostic approach if a patient's general conditions allow [7, 10].

Several articles have shown that radiological investigations including X-rays, CT, lumbosacral and pelvic MRI and, in selected cases, angiography were generally performed during the early assessment of a polytraumatized patient [1, 7].

The role of evoked potentials is still debated in the literature: some authors suggest they may represent a valid adjuvant for diagnosis, monitoring (i.e. during decompression) and prediction of post-operative neurological impairment, and the panel agreed with their usefulness [2, 3, 9, 10].

Eventually, the panel agreed not to consider EMG in lower limbs in acute settings, but did agree on its use in follow-up. Even though some studies have been conducted soon after trauma, literature data support those indications indicating that EMG signs of denervation are not present immediately after the injury but they may appear later, most of the articles suggest at least 10-14 days later, because an EMG is not able to show signs of denervation in a damaged nerve until 2-4 weeks after damage [4, 10, 11, 52–54].

The panel agreed that "patient with cauda equina syndrome" (lower extremities neurological deficit, erectile dysfunction, urinary retention/urinary or faecal incontinence and saddle anesthesia) [14, 15, 44, 50] associated with a sacral fracture represents an absolute indication for sacral reduction and fixation [5, 35–38, 41].

Regarding the association between displaced sacral fractures and cauda equina syndrome, the literature hypothesizes two explanations: a displaced fracture may involve the sacral roots, causing kinking and compression, or the local haematoma may cause compression. Considering these etiologies, the literature suggests sacral laminectomy to be a possible treatment to avoid sacral roots compression, and surgical fixation following decompression should also be considered [1-3, 12]. In these cases, the surgical option should also be considered when there is failure of conservative management without recovery. On the other hand, stretching of roots, or avulsion or no evidence of canal narrowing does not represent an indication for surgery, and in these cases conservative treatment is usually recommended [13, 26]. Some authors, instead, consider cauda equina syndrome to be an absolute indication for early decompression, considering "as soon as safely possible" to be the correct timing [2]. In summary there is no consensus about cauda equina syndrome, and surgical decompression results are debated because patients with "suspected" or "incomplete" cauda equina syndrome have been enrolled, limiting the conclusions [2, 52].

There is still a lot of debate and a lack of data in the literature regarding the best approach and the correct timing for performing a sacral decompression in a patient with cauda equina syndrome. Recently, a review [3] of the clinical data did not demonstrate the benefits of surgical decompression thresholds of 24 or 48 h after symptom onset, and therefore a meaningful division with respect to timing of intervention and eventual bladder function could not be determined [7], depending on many factors including clinical presentation (e.g. saddle anesthesia is considered to be a negative predictor) and time to decompression [61, 62].

The most recurrent cut-off of 72 h has been adopted from spine surgery, some others say 48 h, and some others even say weeks; but still there are no data in support of a valid cut-off which can influence in a positive way the outcome for the patient. In this context, the panel agreed that the correct timing for reduction and fixation is "as early as possible". The panel agreed also that the decisionmaking process should be influenced by the presence of a complete cauda equina syndrome or an incomplete radicular impairment [13].

In the historical literature, non-operative treatment has been the first treatment option, especially when neurological deficit was not present [7].

Surgical intervention is known to facilitate early mobilization, reduce early mortality and improve the long-term outcome [20, 27, 32, 45, 46, 51, 63]. The role of surgery in neurological recovery is still controversial [16].

Complete neurologic recovery occurs in a variable percentage of patients (46.5–62%) [25, 28, 43, 57] with abnormal immediate post-injury neurologic examination, whereas failure to recover any lost function may be seen in upward of 21.9% [15, 16].

The need for, and utility of, surgical nerve root decompression in the acute setting continues to be debated in the literature [4, 13]. Sacral roots subjected to compression, contusion, or traction caused by displacement and angulation of the sacral fracture fragments have a theoretical chance of recovery. A significant association between the presence of an incomplete neurological deficit and full recovery of neurological function has been demonstrated in the literature [13, 14]. On the other hand, no statistically significant association was noted between completeness of neurological injury and recovery of bowel and bladder function specifically (regardless of recovery of lower extremity neurological function). This discrepancy seems to be due to a propensity for complete injuries to recover bowel and bladder function without recovering extremity function [6, 16, 23].

Some authors have suggested that decompression is mandatory in the presence of canal compromise and progressive neurological deficit, regardless of the biomechanical criteria for surgery. In the presence of no progressive deficit or normal neurological status, performing surgery only for decompression has no clear benefits [2, 3, 15].

According to the panel, decompression surgery should be performed firstly through fracture reduction (indirect decompression) and laminectomy should be reserved only for worsening and progressive radicular neurological deficit of the lower limbs [2]; while in isolated and incomplete radicular neurological deficit or when there is no evidence of nerve root compression, a laminectomy after reduction is not recommended.

Regarding an early closed reduction manoeuver, only a few articles in the literature showed the results of early transcondylar traction. In selected cases a technique using manual countertraction and hyperlordosis induced bya pad positioned under the lumbo-sacral junction, has been proposed as a bridge to surgery [19, 20]. The panel agreed that a first attempt with closed reduction through external manoeuvres should not be mandatory because, in their experience, the chances of success in obtaining a good and stable reduction are low [33, 34, 45, 46].

Just a few articles are present in the literature about a possible role of transcondylar traction in displaced sacral fractures, with some authors considering this option to be a bridge to surgery. The panel agreed that it may not be useful in those patients.

We did not find evidence to support pre-operative transcondylar traction, and the panel do not suggest using it.

The literature was in favor of routinely performing fixations after surgical decompression because the decompression itself may lead to increased instability [16, 17, 25, 26].

Debate is still ongoing about which surgical fixation should be preferred; the two most common ways to perform a fixation are sacral screws vs lumbopelvic fixation. Each one has its pros and cons. For sacral screws, it is a minor invasive treatment with good stability of the implant [39, 40] and a lower risk of infections and discomfort; but this technique cannot be used in transverse sacral fractures. The pros of lumbopelvic fixation (also triangular osteosynthesis) are major stability, independent of fracture pattern, useful in insufficiency fractures with bad bone-stock in which sacral screws may not be enough. The cons include it being more expensive and a more invasive treatment with a higher risk of infection and problems with wound healing which could reach up to 16% [19, 20, 26, 48, 67].

Opinion leaders agreed that the final decision depends on the general condition of the patient, the fracture pattern and the surgeon's preference.

The panel reached general agreement about routinely performing a stabilization after surgical decompression, but a consensus was not found about the best stabilization approach, which remains dependent on fracture pattern, patient characteristics and the surgeon's skills.

In a patient who was not initially investigated from a neurological point of view (neither physical examination nor imaging), due to the general circumstances, but then clinical investigation after 72 h identifies a neurological deficit in the presence of a displaced sacral fracture with nerve compression on MRI, a laminectomy after reduction is indicated.

Although there is still a lot of debate and lack of data in the literature regarding delayed decompression, the general rule, as previously reported, is to perform the surgical intervention as soon as possible. Some cases have been published of patients undergoing sacral decompression more than 48–72 h after trauma in neglected neurological impairment or in failure of conservative management, and in some cases good outcomes in terms of neurological recovery have been reported [28]. To sum up, in the literature we could not find a threshold timing of surgery that conclusively correlated with outcome [15, 28]. But generally, a decompression within 48 h is considered the gold standard in the case of cauda equina syndrome [55, 56], and no improvements in outcomes have been recorded in cases where decompression was performed during the initial 24-h window in comparison to the 48-h window [29].

Neurologic symptoms associated with sacral insufficiency fractures are uncommon and occur in 2% of cases. Complete neurological deficits are exceptional. In general, neurological involvement associated with sacral insufficiency fractures resolves with the outcome of the fracture [55, 56].

As a result of the consensus, we also found that experts agreed in recommending surgical stabilization after a sacral decompression in the scenario of an insufficiency fracture, as well as in traumatic sacral fracture.

This study has several limitations; first of all, the study relies on the available literature, and the evidence base for some recommendations is limited. As noted, some statements lack consensus due to limited experience, even in highly specialized centres. Furthermore, the consensus was reached based on the opinions of experts from the Italian Pelvic Trauma Association. While expert opinions carry value, they can be influenced by individual biases and experiences, potentially affecting the reliability of the recommendations. To limit those biases, as far as possible the single surgeon background was considered and only the most skilled and experienced were included. Inter-personal influence bias was limited by individually providing the consensus questions. Some questions were not backed by robust RCTs and unfortunately relied only on case reports, retrospective studies and expert opinions, which may have inherent limitations. Moreover, the study covers a wide range of scenarios, from high-energy trauma to low-energy trauma, and includes different types of sacral fractures. The heterogeneity of the patient population and fracture patterns may impact the generalizability of the recommendations. While the consensus attempted to address various scenarios, some statements still lack agreement among the experts, indicating ongoing debates and uncertainties in the field. Further research and collection of clinical data are clearly necessary to support the best management of these patients.

Appendix

See Table 1.

Table 1 Statement supported by the consensus

DIAGNOSTIC PROTOCOL

1. In case a complete neurological examination (e.g. intubated polytraumatized patient) can't be performed, pelvic Xray are useful

2. In case a complete neurological examination (e.g. intubated polytraumatized patient) can't be performed, CT scan is useful

3. In case a complete neurological examination (e.g. intubated polytraumatized patient) can't be performed, hip and pelvis MRI is useful

4. In case a complete neurological examination (e.g. intubated polytraumatized patient) can't be performed, Lumbosacral MRI is useful

5. In case a complete neurological examination (e.g. intubated polytraumatized patient) can't be performed, Lumbosacral Evoked lower extremities potentials are useful

6. Lower extremities EMG should be not used in an acute setting

TREATMENT AND TIMING IN PATIENT WITH CAUDA EQUINA SYNDROME

7. In a patient with cauda equina syndrome (lower extremities neurological deficit, erectile dysfunction, urinary retention/urinary or fecal incontinence and saddle anaesthesia) associated with a sacral fracture represents an absolute indication to sacral reduction and fixation

8. In a patient with cauda equina syndrome (lower extremities neurological deficit, erectile dysfunction, urinary retention/urinary or fecal incontinence and saddle anaesthesia) associated with a sacral fracture, the correct timing for reduction and fixation is "as early as possible" TREATMENT IN PATIENT WITH HIGH ENERGY TRAUMA

9. An isolated and complete radicular neurological deficit of the lower limbs does not represent an indication to laminectomy after reduction in case of a displaced sacral fracture in a high energy trauma associated with an imaging suggestive of root compression

10. An isolated and incomplete radicular neurological deficit of the lower limbs does not represent an indication to laminectomy after reduction in case of a displaced sacral fracture in a high energy trauma associated with an imaging suggestive of root compression

11. Worsening and progressive radicular neurological deficit of the lower limbs represents an indication to laminectomy after reduction in case of a displaced sacral fracture in a high energy trauma associated with an imaging suggestive of root compression

12. In case of a displaced sacral fracture and neurological deficit with an imaging showing no evidence of nerve root compression, a laminectomy after reduction is not be indicated

TREATMENT IN PATIENT WITH LATE DIAGNOSIS

13. In a patient who was not initially investigated from a neurological point of view (neither physical examination nor imaging), due to the general conditions, clinical investigation after 72 hours identifies a neurological deficit in presence of a displaced sacral fracture with nerve compression on MRI, a laminectomy after reduction is indicated

SURGICAL TECHNIQUE

14. In case of indication to perform a sacral decompression, a first attempt with closed reduction through external manoeuvres is not mandatory 15. Transcondylar traction does not represent a valid method of closed decompression in unstable unilateral pelvic fractures and vertical shear type fractures

16. Following a sacral decompression, should a sacral fixation (e.g. sacroiliac screw, triangular osteosynthesis, lumbopelvic fixation) be performed TREATMENT IN PATIENT WITH LOW ENERGY TRAUMA

17. An isolated and complete radicular neurological deficit of the lower limbs represents an absolute indication to laminectomy after reduction in case of a displaced sacral fracture in a low energy trauma associated with an imaging suggestive of root compression

18. An isolated and incomplete radicular neurological deficit of the lower limbs does not represent an absolute indication to laminectomy after reduction in case of a displaced sacral fracture in a low energy trauma associated with an imaging suggestive of root compression

19. Worsening and progressive radicular neurological deficit of the lower limbs represents an indication to laminectomy after reduction in case of a displaced sacral fracture in a low energy trauma associated with an imaging suggestive of root compression

20. In case of a displaced sacral fracture and neurological deficit in a low energy trauma, surgical fixation after performing a sacral decompression is indicated

Acknowledgements

None

Author contributions

AA, BVL, CA, LF and MU: study conception and design, supervision. BA, PL, SL, SA: bibliography analysis, manuscript writing and revisions. MA, AA, CB, MB, FB, SC, MC, FC, MC, FA, RE, AF, CG, GPD, FL, AM, MO, AP, RP, FS, SGR, MS, KZ and AM: survey conception and contribution of important scientific knowledge, final approval.

Funding

No funding was received.

Availability of data and materials

Data are available from the University of Turin local repository.

Declarations

Ethics approval and consent to participate

This study received a waiver from the ethical committee "Interaziendale A.O.U. Città della Salute e della Scienza di Torino". No patient was involved in this survey, and all the involved surgeons gave their consent to participate.

Consent for publication

All the authors gave their consent for publication.

Competing interests

The authors declare that they have no known competing financial interests or personal relationships that could have appeared to influence the work reported in this paper.

Author details

¹Università degli studi di Torino, Viale 25 Aprile 137 Int 6, 10133 Turin, Italy. ²APSS Trento, Trento, Italy. ³Università degli studi di Brescia, Brescia, Italy. ⁴Università Cattolica del Sacro Cuore, Rome, Italy. ⁵ASST Grande Ospedale Metropolitano Niguarda di Milano, Milan, Italy.⁶Università degli studi di Milano. Milan, Italy. ⁷Tanta University, Tanta, Egypt. ⁸Ospedale Sant'Eugenio di Roma, Rome, Italy. ⁹Policlinico Casilino di Roma, Rome, Italy. ¹⁰Ospedale Mazzoni di Ascoli, Ascoli Piceno, Italy.¹¹Humanitas Research Hospital Rozzano, Rozzano, Italy. ¹²ASST degli spedali Civili di Brescia, Brescia, Italy. ¹³ASST Papa Giovanni XXIII di Bergamo, Bergamo, Italy. ¹⁴Ospedale Maggiore di Bologna, Bologna, Italy. ¹⁵Ospedale Civile Santo Spirito di Pescara, Pescara, Italy. ¹⁶Università degli studi di Cagliari, Cagliari, Italy.¹⁷Ospedale Augusto Murri di Fermo, Fermo, Italy. ¹⁸Università degli studi di Bologna, Bologna, Italy. ¹⁹Università degli studi di Roma, ASST degli spedali Civili di Brescia, Brescia, Italy.²⁰Università degli studi di Bari, Bari, Italy.²¹Ospedali Riuniti di Ancona/Università degli studi di Ancona, Ancona, Italy.²²Università degli studi di Genova, Genoa, Italy.²³Ospedale SS Antonio e Biagio di Alessandria, Alessandria, Italy.

Received: 12 July 2023 Accepted: 2 August 2023 Published: 4 September 2023

References

- 1. Yi C, Hak DJ (2012) Traumatic spinopelvic dissociation or U-shaped sacral fracture: a review of the literature. Injury 43(4):402–8
- Kepler CK, Schroeder GD, Hollern DA, Chapman JR, Fehlings MG, Dvorak M et al (2017) Do formal laminectomy and timing of decompression for patients with sacral fracture and neurologic deficit affect outcome? J Orthop Trauma. https://doi.org/10.1097/BOT.00000000000095
- 3. Santolini E et al (2020) Sacral fractures: issues, challenges, solutions. EFORT Open Rev. https://doi.org/10.1302/2058-5241.5.190064
- Metha S et al (2006) Sacral fractures. J Am Acad Orthop Surg. https://doi. org/10.5435/00124635-200611000-00009
- 5. Denis F, Davis S, Comfort TS (1988) Sacral fractures: an important problem. Retrospective analysis of 236 cases. Clin Orthop 27:67–81
- Fehlings MG, Vaccaro A, Wilson JR, Singh A, Cwadotte DW, Harrop JS, Aarabi B, Shaffrey C, Dvorak M, Fisher C, Arnold P, Massicotte EM, Lewis S, Rampersaud R (2012) Results of the surgical timing in acute spinal cord injury study (STASCIS). PLoS One 7(2):e32037
- Grieser T (2020) Radiological diagnosis of pelvic ring fractures. Radiologe 60:226
- Buhl LK, Bastos AB, Pollard RJ et al (2021) Neurophysiologic intraoperative monitoring for spine surgery: a practical guide from past to present. J Intensive Care Med 36(11):1237–1249
- Ajoe T (2006) Guideline 9D: guidelines on short-latency somatosensory evoked potentials. Am J Electroneurodiagnostic Technol 46(3):287–300
- Di Lazzaro V, Pilato F, Oliviero A, Saturno E, Dileone M, Tonali PA (2004) Role of motor evoked potentials in diagnosis of cauda equina and lumbosacral cord lesions. Neurology. https://doi.org/10.1212/01.wnl.00001 47296.97980.ca
- Partanen JV, Danner R (1982) Fibrillation potentials after muscle injury in humans. Muscle Nerve 5:S70–S73
- 12. Campbell WW (2008) Evaluation and management of peripheral nerve injury. Clin Neurophysiol 119:1951
- Phelan STJD, Bishay M (1991) Conservative management of the transverse fractures of the sacrum with neurological features. J Bone Joint Surg 73:969–971
- Kuris EO et al (2021) Evaluation and management of cauda equina syndrome. Am J Med. https://doi.org/10.1016/j.amjmed.2021.07.021
- Thakur JD, Storey C, Kalakoti P et al (2017) Early intervention in cauda equina syndrome associated with better outcomes: a myth or reality? Insights from the Nationwide Inpatient Sample database (2005–2011). Spine J 17:1435–1448
- La Rosa G, Conti A, Cardali S, Cacciola F, Tomasello F (2004) Does early decompression improve neurological outcome of spinal cord injured

patients? Appraisal of the literature using a meta-analytical approach. Spinal Cord 42:503–512

- Lindahl J, Mäkinen TJ, Koskinen SK, Söderlund T (2014) Factors associated with outcome of spinopelvic dissociation treated with lumbopelvic fixation. Injury 45:1914–1920
- Thaunat M et al (2008) Transcondylar traction as a closed reduction technique in vertically unstable pelvic ring disruption. Int Orthop (SICOT). https://doi.org/10.1007/s00264-006-0283-8
- Ruatti S et al (2013) Technique for reduction and percutaneous fixation of U- and H-shaped sacral fractures. Orthop Traumatol Surg Res. https://doi. org/10.1016/j.otsr.2013.03.025
- Latenser BA, Gentilello LM, Tarver AA, Thalgott JS, Batdorf JW (1991) Improved outcome with early fixation of skeletally unstable pelvic fractures. J Trauma 31:28–31
- 21. Sabiston CP (1986) Wing PC Sacral fractures: classification and neurologic implications. J Trauma 26:1113–1115
- 22. Oransky M, Gasparini G (1997) Associated lumbosacral junction injuries (LSJIs) in pelvic fractures. J Orthop Trauma 11:509–512
- Lim PAC, Tow AM (2007) Recovery and regeneration after spinal cord injury: a review and summary of recent literature. Ann Acad Med Singap 36:49
- 24. Garozzo D, Zollino G, Ferraresi S (2014) In lumbosacral plexus injuries can we identify indicators that predict spontaneous recovery or the need for surgical treatment? Results from a clinical study on 72 patients. J Brachial Plex Peripher Nerve Inj 9(1):1
- Kempen DHR, Delawi D, Altena MC, Kruyt MC, van den Bekerom MPJ, Oner FC, Poolman RW (2018) Neurological outcome after traumatic transverse sacral fractures. JBJS 6:e1
- Lykomitros VA, Papavasiliou KA, Alzeer ZM, Sayegh FE, Kirkos JM, Kapetanos GA (2010) Management of traumatic sacral fractures: A retrospective case-series study and review of the literature. Injury 41:266
- 27. Gribnaud AJG et al (2009) U-shaped sacral fractures: Surgical treatment and quality of life. Injury 40:1040
- 28. Schnaid E, Eisenstein SM, Drummond-Webb J (1985) Delayed posttraumatic cauda equina compression syndrome. J Trauma 25:1099–101
- 29. Bulloch L, Thompson K, Spector L (2022) Cauda equina syndrome. Orthop Clin North Am 53(2):247–254
- Hunt N, Jennings A, Smith M (2002) Current management of U-shaped sacral fractures or spinopelvic dissociation. Injury 33:123–126
- Taguchi TKS, Kaneko K, Yugue D (1999) Operative management of displaced fractures of the sacrum. J Orthop Sci 4:347–352
- Bellabarba C, Schildhauer A, Vaccaro AR, Chapman JR (2006) Complications associated with surgical stabilization of high-grade sacral fracture dislocations with spino-pelvic instability. Spine 31:S80–S88
- Nork SE, Jones CB, Harding SP, Mirza SK, Routt MLC Jr (2001) Percutaneous stabilization of U-shaped sacral fractures using iliosacral screws: technique and early results. J Orthop Trauma 15:238–246
- 34. Routt MCL Jr, Nork SE, Mills WJ (2000) Percutaneous fixation of pelvic ring disruptions. Clin Orthop Related Res 375:15–29
- Templeman DGJ, Duwelius P, Olson S, Davidson M (1996) Internal fixation of displaced fractures of the sacrum. Clin Orthop Related Res 329:180–185
- Schildhauer TAJC, Muhr G (1998) Triangular osteosynthesis of vertically unstable sacrum fractures: a new concept allowing early weight-bearing. J Orthop Trauma 12:307–314
- Mouhsine E, Wettstein M, Schizas C et al (2006) Modified triangular osteosynthesis of unstable sacrum fractures. Eur Spine J 15:857–863
- Ebraheim NA, Savolaine ER, Shapiro P, Houston T, Jackson WT (1991) Uni lateral lumbosacral facet dislocation associated with vertical shear frac- ture. J Orthop Trauma 5:498–503
- Schildhauer TALW, Chapman JR, Henley MB, Tencer AL, Routt MLC Jr (2003) Triangular osteosynthesis and iliosacral screw fixation for unstable sacral fractures: a cadaveric and biomechanical evaluation under cyclic loads. J Orthop Trauma 17:22–31
- McCord DH, Cunningham BW, Shono Y, Myers JJ, McAfee PC (1992) Biomechanical analysis of lumbosacral fixation. Spine 17:S235–S243
- Baldwin NG, Kern MB, Cahill DW (2008) Complex lumbosacropelvic fixation techniques. In: Benzel EC (ed) Spine surgery: techniques, complication avoidance, and management, 2nd edn. Elsevier, Amsterdam, pp 1576–1585

- Schildhauer TAMP, Chapman JR, Mann FA (2002) Anatomic and radiographic considerations for placement of transiliac screws in lumbopelvic fixation. J Spinal Dis Tech 15:199–205
- Dussa CU, Soni BM (2008) Influence of type of management of transverse sacral fractures on neurological outcome. A case series and review of literature. Spinal Cord 46:590–4
- 44. Fisher RG (1998) Sacral fracture with compression of cauda equina: surgical treatment. J Trauma. https://doi.org/10.1097/00005373-19881 2000-00013
- 45. Ruatti S, Boudissa M, Kerschbaumer G, Milaire M, Tonetti J (2019) Effectiveness of closed reduction and percutaneous fixation of isolated sacral fractures. Functional outcomes and sagittal alignment after 3.6 years in 20 patients. Orthop Traumatol Surg Res 105(4):719–25. https:// doi.org/10.1016/j.otsr.2019.02.021
- Barcellos ALL, da Rocha VM, Guimarães JAM (2017) Current concepts in spondylopelvic dissociation. Injury 48:S5-11. https://doi.org/10.1016/ S0020-1383(17)30789-
- 47. Ferris B, Hutton P (1983) Anteriorly displaced transverse fracture of the sacrum at the level of the sacro-iliac joint. J Bone Joint Surg 65:407–40
- Shah DS et al (2019) Minimally invasive lumbopelvic fixation for unstable U-type sacral fractures. Cureus. https://doi.org/10.7759/cureus.5621
- Schroeder GD, Kurd MF, Kepler CK, Krieg JC, Wilson JR, Kleweno CP et al (2016) The development of a universally accepted sacral fracture classification: a survey of AOSpine and AOTrauma members. Glob Spine J 6(7):686–694
- 50. Spector LR, Madigan L, Rhyne A, Darden B, Kim D (2008) Cauda equina syndrome. J Am Acad Orthop Surg 16:471–479
- Srikandarajah N, Wilby M, Clark S, Noble A, Williamson P, Marson T (2018) Outcomes reported after surgery for cauda equina syndrome: a systematic literature review. Spine (Phila Pa 1976) 43(17):E1005–E1013
- Korse NS, Veldman AB, Peul WC, Vleggeert-Lankamp CLA (2017) The long term outcome of micturition, defecation and sexual function after spinal surgery for cauda equina syndrome. PLoS One 12:e0175987
- Burgess AR, Eastridge BJ, Young JWR, Ellison TS, Ellison PS, Poka A et al (1990) Pelvic ring disruptions: effective classification system and treatment protocols. J Trauma 30:848–56
- Guang Y, Wei C, Xu L, et al. Influences of lateral, front-rear and rotational displacements on injury to sacral nerves in fractures of sacral zone II. Chinese Journal of Orthopaedic Trauma . 2015;17:191–194.
- Lee J-H et al (2011) Delayed neurological insufficiency caused by transverse sacral fracture after minor trauma in elderly patients. Neurol Med Chir (Tokyo) 51:427–430
- Toussirot E, Bereau M, Aubry S (2020) L5 radiculopathy with neurological deficit due to sacral insufficiency fracture. J Rheumatol 47(6):939–940
- Kimura J (2001) Anatomy and physiology of the peripheral nerve. In: Electrodiagnosis in disease of nerve and muscle. Oxford University Press, New York, pp 63–91
- Sutter M, Eggspuehler A, Muller A, Dvorak J (2007) "Multimodal intraoperative monitoring: an overview and proposal of methodology based on 1,017 cases. Society 16:153–161
- Sutter M, Eggspuehler A, Jeszenszky D et al (2019) The impact and value of uni- and multimodal intraoperative neurophysiological monitoring (IONM) on neurological complications during spine surgery: a prospective study of 2728 patients. Eur Spine J 28(3):599–610
- Tsirikos AI, Duckworth AD, Henderson LE, Michaelson C (2020) Multimodal intraoperative spinal cord monitoring during spinal deformity surgery: efficacy, diagnostic characteristics, and algorithm development. Med Princ Pract 29(1):6–17
- Porat M, Orozco F, Goyal N, Post Z, Ong A (2013) Neurophysiologic monitoring can predict iatrogenic injury during acetabular and pelvic fracture fixation. HSS J 9(3):218–222. https://doi.org/10.1007/s11420-013-9347-7
- 62. Chau AM, Xu LL, Pelzer NR, Gragnaniello C (2014) Timing of surgical intervention in cauda equina syndrome: a systematic critical review. World Neurosurg 81:640–650
- Xie YL, Cai L, Ping AS, Lei J, Deng ZM, Hu C, Zhu XB (2018) Lumbopelvic fixation and sacral decompression for u-shaped sacral fractures: surgical management and early outcome. Curr Med Sci 38:684–690
- Fehlings M, Tator C (1999) An evidence-based review of decompressive surgery in acute spinal cord injury: rationale, indications, and timing based on experimental and clinical studies. J Neurosurg Spine 91:1–11

- 65. Vaccaro AR et al (2004) Diagnosis and management of sacral spine fractures. Instr Course Lect 53:375
- 66. La Rocca G, Mazzucchi E, Pignotti F, Nasto LA, Galieri G, Rinaldi P, De Santis V, Pola E, Sabatino G (2023) Navigated, percutaneous, three-step technique for lumbar and sacral screw placement: a novel, minimally invasive, and maximally safe strategy. J Orthop Traumatol 24(1):32. https://doi.org/10.1186/s10195-023-00696-5
- Aprato A et al (2016) Direct and indirect costs of surgically treated pelvic fractures. Arch Orthop Trauma Surg. https://doi.org/10.1007/ s00402-015-2373-9
- Dussa CU et al (2008) Influence of type of management of transverse sacral fractures on neurological outcome. A case series and review of literature. Spinal Cord. https://doi.org/10.1038/sc.2008.59

Publisher's Note

Springer Nature remains neutral with regard to jurisdictional claims in published maps and institutional affiliations.

Submit your manuscript to a SpringerOpen[®] journal and benefit from:

- Convenient online submission
- ► Rigorous peer review
- Open access: articles freely available online
- High visibility within the field
- Retaining the copyright to your article

Submit your next manuscript at ► springeropen.com